Najjari L<sup>1</sup>, Blum R<sup>1</sup>, Hennemann J<sup>1</sup>, Maass N<sup>1</sup>, Kirschner-Hermanns R<sup>1</sup>

1. University of Aachen

# USING CONTRAST INVERSION TO EXTEND THE DIAGNOSTIC VALUE OF PERINEAL ULTRASOUND IN WOMEN SUFFERING FROM URINARY INCONTINENCE

## Hypothesis / aims of study

The aim of our study was to show how using contrast inversion extends the diagnostic value of perineal ultrasound in women suffering from urinary incontinence, in particular with regard to paraurethral abnormalties.

# Study design, materials and methods

To assess the practical value of contrast inversion in daily routine, 19 women with urinary incontinence underwent perineal ultrasound examination. Pictures were converted to contrast inversion and then checked for the visibility of sonographic reference points for urogynecological measurements (urethra, meatus urethrae internus, vesical base) by two independent evaluators both in B-mode and contrast inversion. Visibility in B-mode and contrast inversion was compared using  $p_o$  (coefficient of agreement) and results were then tested for significance using a two-tailed t-test.

In addition, in our clinical routine we detected several paraurethral abnormalties (paraurethral abscess, glandula paraurethralis, urethral diverticulum) as well as some interesting postoperative findings, which are being contrasted in B-Mode and contrast inversion (see figures below).

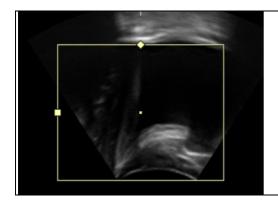

Figure 1a: Measurement of the retrovesical angle is unsuccessful in B-mode since the urethra cannot be visualized.

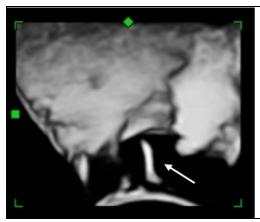

Figure 1b: After conversion of figure 1a to contrast inversion the urethra can be visualized and the measurement is successful.

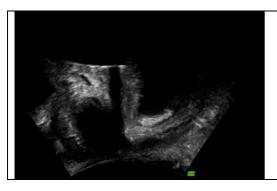

Figure 2a: A Skene's gland in B-mode. A distinction of the gland from the urethra is impossible suggesting a urethral diverticulum to the examiner.

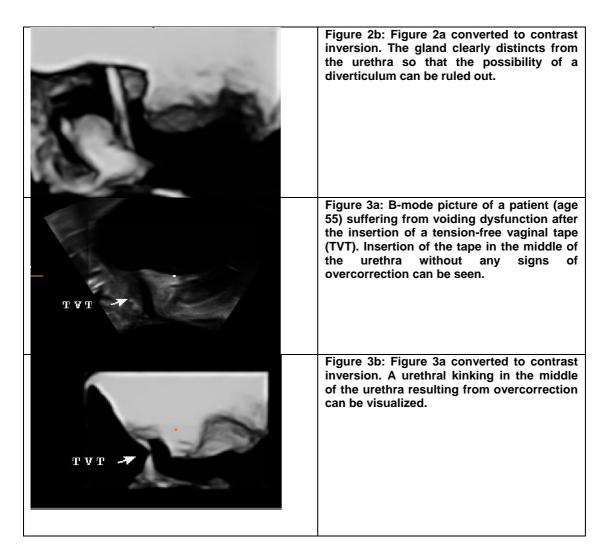

#### Results

There was no significant difference between contrast inversion and B-mode with regard to the reproducibility of visibility of the three sonographic reference points. Contrast inversion was superior in depicting paraurethral abnormalties and postoperative findings.

# Interpretation of results

Concerning sonographic routine evaluation the two modes do not reveal any significant difference and can be replaced by each other. For the ultrasound evaluation of paraurethral abnormalties, contrast inversion provides better contour sharpness than the B-mode, suggesting a higher diagnostic value for ambiguous anatomical settings. The nature of contrast inversion nevertheless facilitates misinterpretations and therefore requires frequent comparison with B-mode pictures.

## Concluding message

In conclusion, we propose contrast inversion as a refinement to conventional ultrasound in women with urinary incontinence as it is comparable to the B-mode regarding clinical routine and can be helpful in difficult cases such as paraurethral abnormalties.

Specify source of funding or grant	NONE
Is this a clinical trial?	Yes
Is this study registered in a public clinical trials registry?	No
Is this a Randomised Controlled Trial (RCT)?	No
What were the subjects in the study?	HUMAN
Was this study approved by an ethics committee?	Yes
Specify Name of Ethics Committee	Ethics Committee of the RWTH Aachen University
	Pauwelstraße 30
	52074 Aachen
Was the Declaration of Helsinki followed?	Yes
Was informed consent obtained from the patients?	Yes