

Right Ureteral Obstruction and Autonomic Dysreflexia Following Suprapubic Catheter Migration : A Rare Case Report



Male patient 24 y.o



Traumatic spinal cord injury (T3 ASIA A)



Low BC + Difficult CIC



Open Cystostomy



Autonomic Dysreflexia secondary to SPC ureteral migration



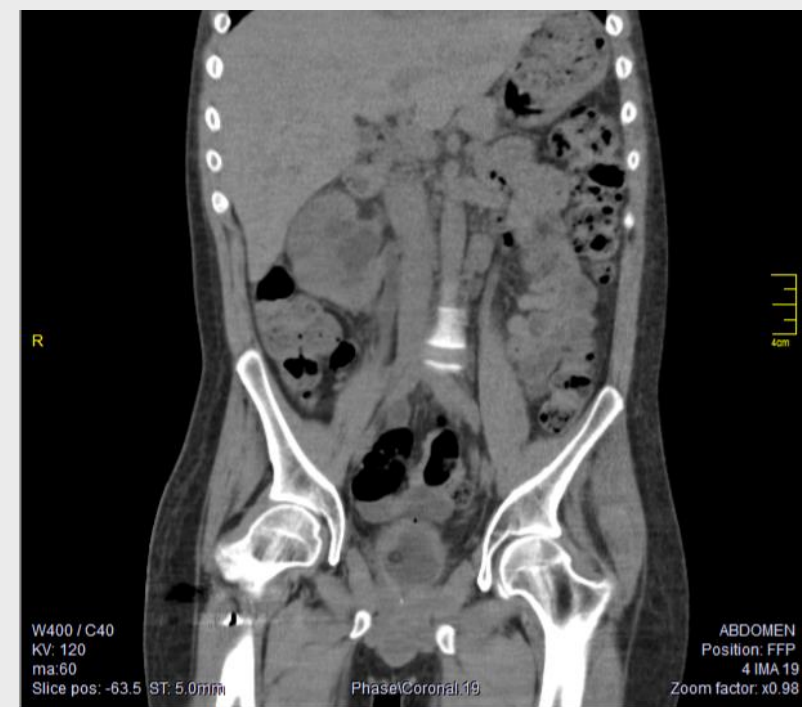

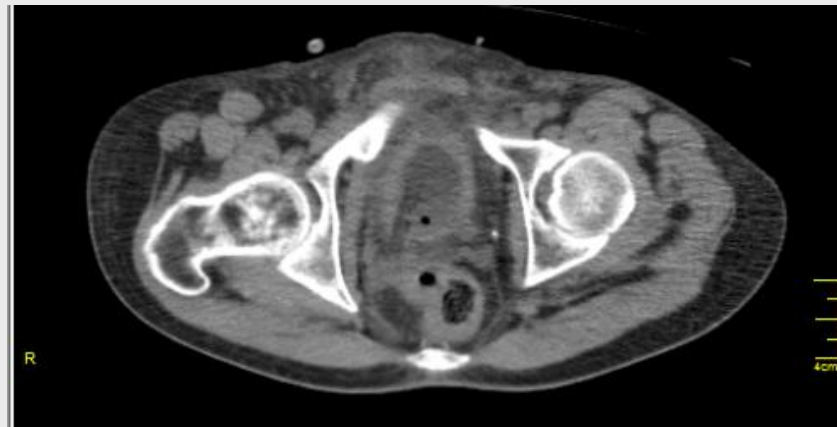

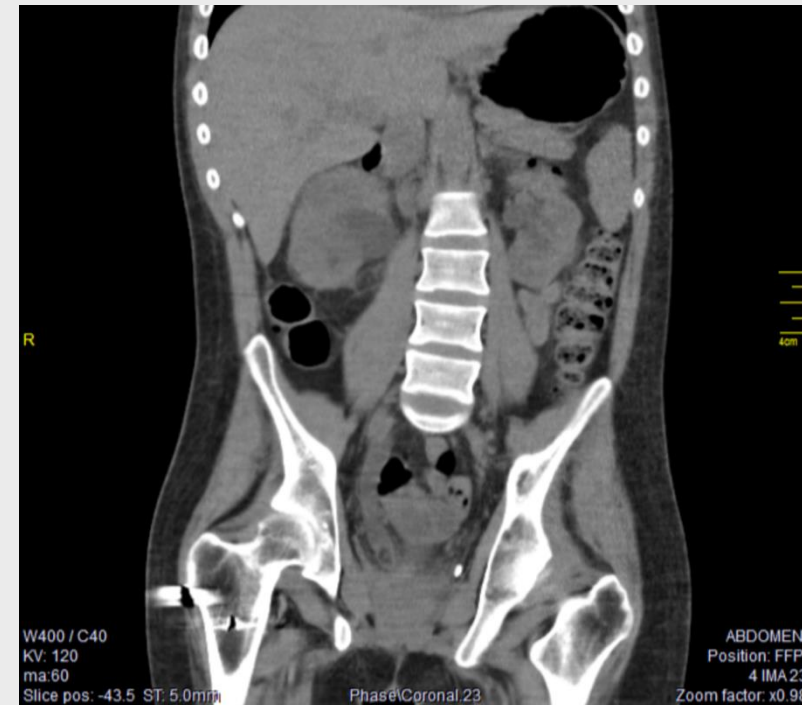

1. BRASCHI, Emmanuel, Instituto de Rehabilitación Psicofísica del Sur

2. PENAFIEL, Juan, Avranches Granville Hospital

www.ics-eus.org/2025/abstract/27107